



Paciente: JORDANA DA ROSA PINHEIRO

Idade: 33a 7m 8d

Data: 19/07/2022

Dr(a): EDUARDA VIANA

Análise USP



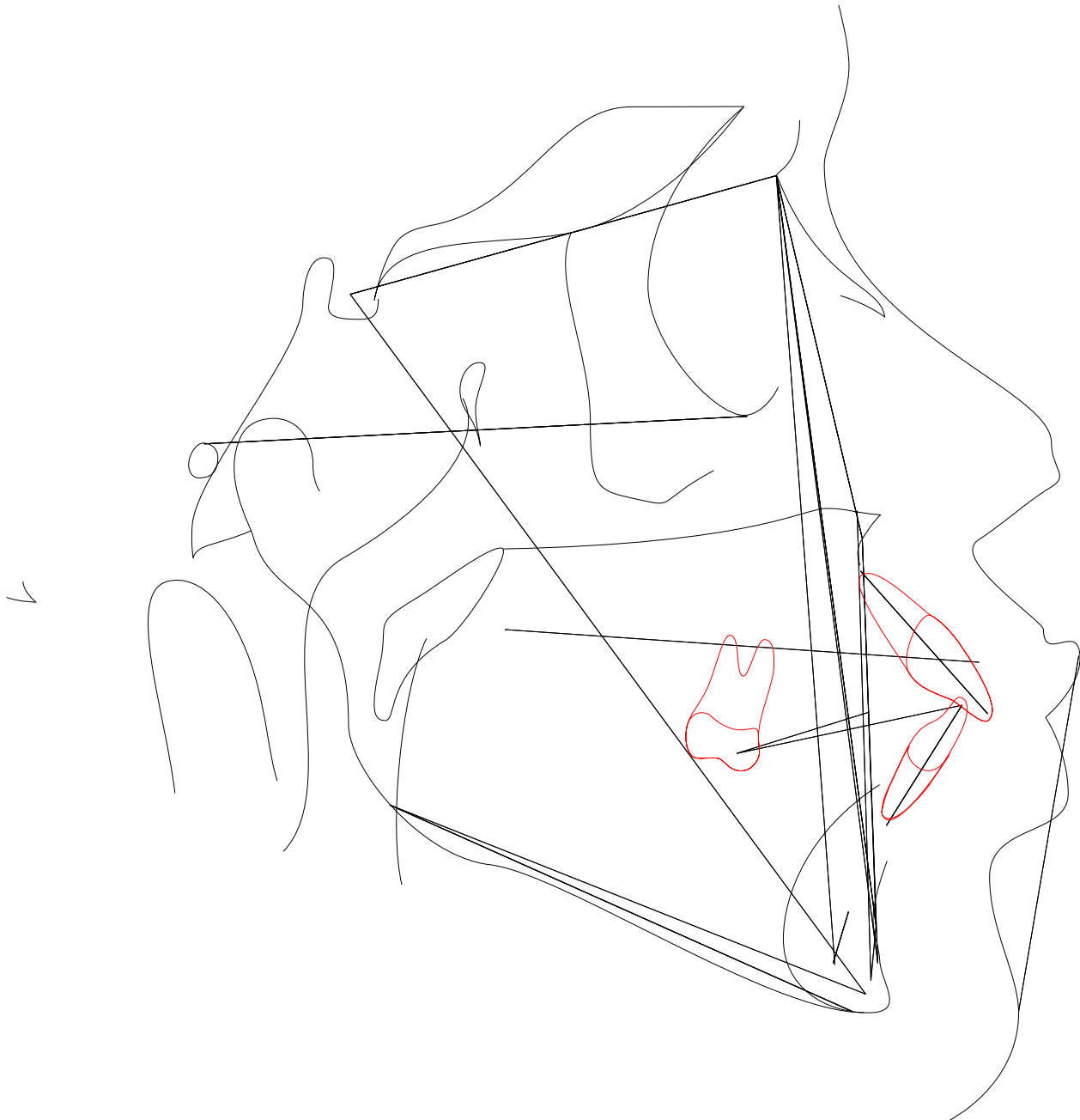

Paciente: JORDANA DA ROSA PINHEIRO
Idade: 33a 7m 8d
Dr(a): EDUARDA VIANA

Data: 19/07/2022

Análise USP

	Fator	Valor Obtido	Padrão	Desvio	Classe	Representação Gráfica
1	N-Pog.Po.Orb (N-Pog.Po.Orb)	94,442°	88 ± 1	6,442	---	
2	NAP ((f)NA.APog)	11,245°	0 ± 2	11,245	Perfil convexo	
3	S-N.A (S-N.A)	87,783°	82 ± 2	5,783	Protrusão maxilar	
4	S-N.B (S-N.B)	82,029°	80 ± 2	2,029	Protrusão mandibular	
5	A-N.B ((A-N).(N-B))	5,754°	2 ± 2	3,754	Cl II esquelética	
6	S-N.D (S-N.D)	78,688°	76 ± 0	2,688	---	
7	N-S.Gn (N-S.Gn)	69,154°	67 ± 0	2,154	---	
8	SN.Ocl (S-N.Ppd-lII)	3,483°	14 ± 0	-10,517	---	
9	S-N.Go-Me (S-N.Go-Me)	39,589°	32 ± 0	7,589	---	
10	Go-Gn.Ocl (Go-Gn.Ocl)	38,97°	18 ± 0	20,97	---	
11	1/.1 ((Ais-lis).(Aii-lII))	106,129°	131 ± 0	-24,871	---	
12	1/.NS (1/.NS)	116,171°	103 ± 0	13,171	---	
13	/1-Orbita (/1-Orbita)	2,627mm	5 ± 0	-2,373	---	
14	1/.NA (1/.NA)	28,388°	22 ± 5	6,388	Incisivo superior vestibularizado	
15	1/-NA (1/-NA)	11,744mm	4 ± 0	7,744	Incisivo superior protuído	
16	/1.NB ((lII-Aii).(N-B))	39,73°	25 ± 4	14,73	Incisivo superior vestibularizado	
17	/1-NB (lII-(N-B))	16,423mm	4 ± 0	12,423	Incisivo superior protuído	
18	/1-NPog (lII-(N-Pog))	16,749mm	0 ± 0	16,749	---	
19	H.N-B (H.N-B)	17,174°	10,5 ± 1,5	6,674	---	
20	H-Nariz (Pn-LsPog')	-9,171mm	10 ± 1	-19,171	---	
21	Pog-NB (Pog-(N-B))	-0,472mm	---	-19,171	---	
22	Eminência Mentoniana (B-E-Go-Me)	2,545mm	7 ± 1	-4,455	---	
23	FMIA ((Po-Or).(Aii-lII))	54,949°	68 ± 0	-13,051	---	
24	FMA ((Go-Me).(Po-Or))	26,94°	25 ± 0	1,94	---	
25	IMPA ((Me-Go).(Aii-lII))	98,111°	87 ± 0	11,111	---	
26	TPi (TPi)	-5,792mm	---	11,111	---	
	Grupo					



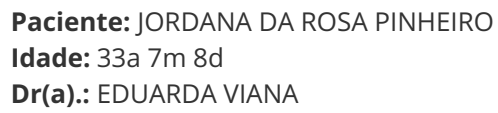

Data: 19/07/2022

	Fator	Valor Obtido	Padrão	Desvio	Classe	Representação Gráfica
27	/1-Linha I (Iii-P'E)	-14,253mm	0 ± 0	-14,253	---	
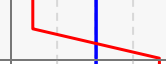

28	Go-Me.V-T (Go-Me.V-T)	82,658°	72 ± 0	10,658	---	
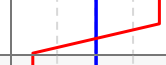

29	F.V-T (F.V-T)	70,402°	81 ± 0	-10,598	---	
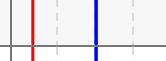

30	A-V-T (A-V-T)	-13,518mm	3 ± 0	-16,518	---	
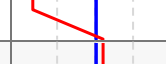

31	Iii-V-T (Iii-V-T)	7,103mm	6 ± 0	1,103	---	
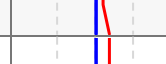

32	H.V-T (H.V-T)	7,102°	5 ± 0	2,102	---	
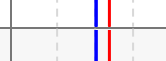

33	NA.APog (NA.APog)	11,245°	---	2,102	---	
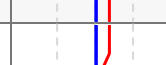

34	Convexidade do Ponto A (A-N-Pog)	5,594mm	---	2,102	---	



Paciente: JORDANA DA ROSA PINHEIRO
Idade: 33a 7m 8d
Dr(a): EDUARDA VIANA

Data: 19/07/2022

ANÁLISE SINTÉTICA

Análise USP

NAP:	Perfil convexo
S-N.A:	Protrusão maxilar
S-N.B:	Protrusão mandibular
A-N.B:	CI II esquelética
1/.NA:	Incisivo superior vestibularizado
1/-NA:	Incisivo superior protuído
/1.NB:	Incisivo superior vestibularizado
/1-NB:	Incisivo superior protuído