



Beatriz Santos Gonçalves

Dr(a). Dra. Isabela Almeida C. Seneme

Idade: 18a.10m.

Data: 12/09/2025

Sexo: Feminino



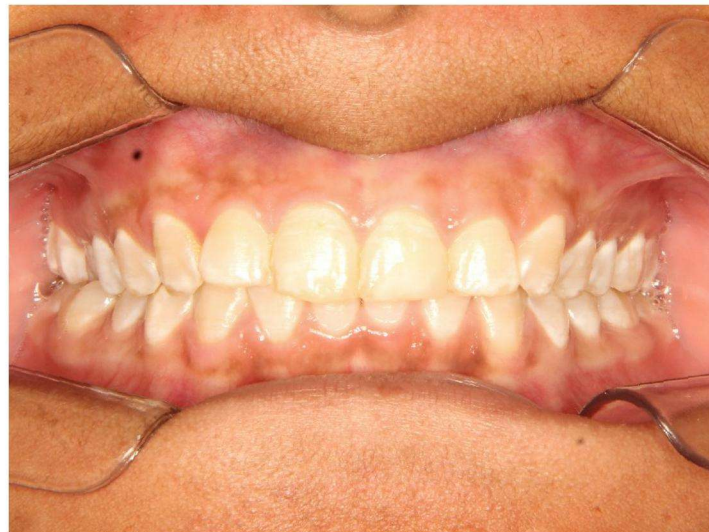

Intra-Oral-Frontal



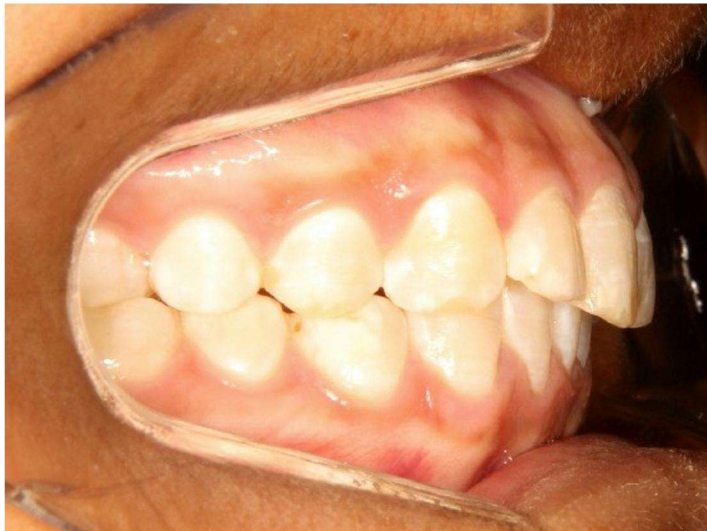

Intra-Oral-Direita



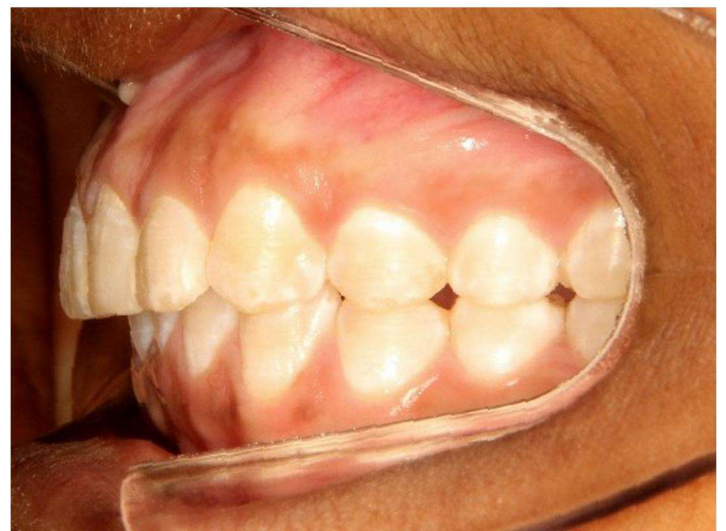

Intra-Oral-Esquerda



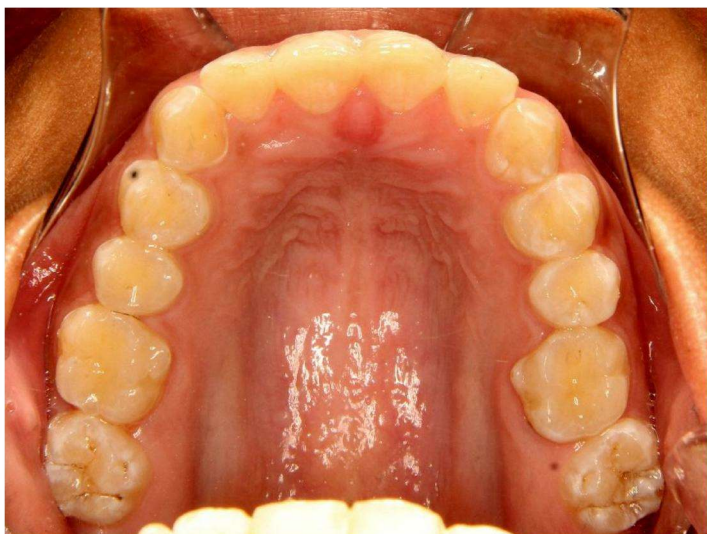

Oclusal Superior



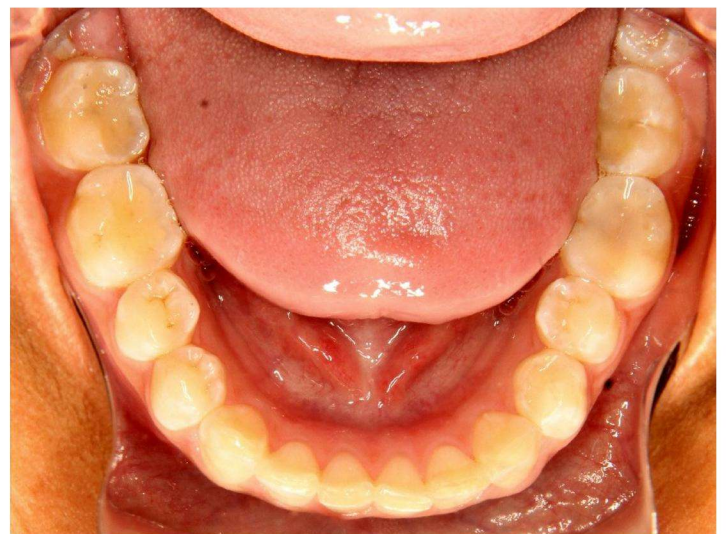

Oclusal Inferior

Fotos Intra Bucais